# OPERATIVE VAGINAL DELIVERY



#### CONTENTS

- . Introduction
- Operative Vaginal Delivery Definition
- Classification, Indications and Prerequisites
- Forceps and Vacuum Delivery
- Complication
- Prevention
- Conclusion

#### INTRODUCTION

An operative delivery refers obstetric procedure in which active measures are taken to accomplish delivery.

These procedures can be divided into operative vaginal delivery (OVD) and cesarean section.

We are concerned here with the operative vaginal delivery (OVD).

### **OVD**

# What & Why?

What: Direct traction on the fetal head with forceps or vacuum

Why: Indications for vacuum and forceps are the same (see next slide)

#### INDICATIONS OF OVD

	TI ID I OI I O I O I D		
FETAL	<ul> <li>Malposition with relative dystocia (e.g. occiput posterior or transverse).</li> <li>Suspected or anticipated fetal compromise.</li> </ul>		
MATERNAL	1-Shorten and reduce the effects of the second stage of labor on medical conditions;  - cardiac disease, NYHA III or IV  - hypertensive crises  - myasthenia gravis  - spinal cord injury patients at risk of autonomic dysreflexia  - proliferative retinopathy  2- Inadequate progression of labor;  - Nulliparous women 2hrs without epidural analgesia (EA)/3hrs with EA)  - Multiparous women 1hr without EA/2hrs with EA.  3-Maternal fatigue/exhaustion		

#### **CONTRAINDICATIONS OVD**

ABSOLUTE	RELATIVE
<ol> <li>Operator inexperience</li> <li>Incompletely dilated cervix</li> <li>Unknown fetal position</li> <li>Unengaged head</li> <li>Undeliverable malpresentation e.g. brow or face mento-posterior.</li> <li>Suspected CPD (assess with abdominal and pelvic assessment).</li> <li>Ventouse delivery: Gestation &lt; 36+0 weeks (risk of intracranial hemorrhage and cephal-hematoma).</li> </ol>	<ol> <li>1.Predisposition to fracture (e.g. osteogenesis imperfecta).</li> <li>2. Suspected bleeding disorder such as hemophilia or alloimmune thrombocytopenia.</li> <li>3. Vertically transmitted disease i.e. HIV.</li> </ol>

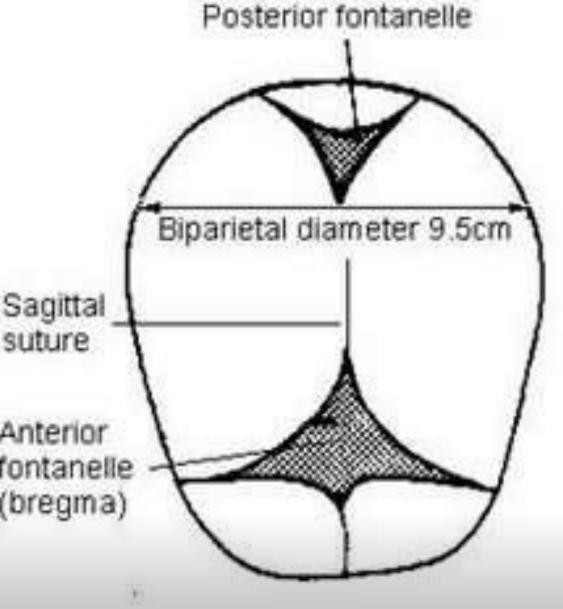

The fetal head diameters

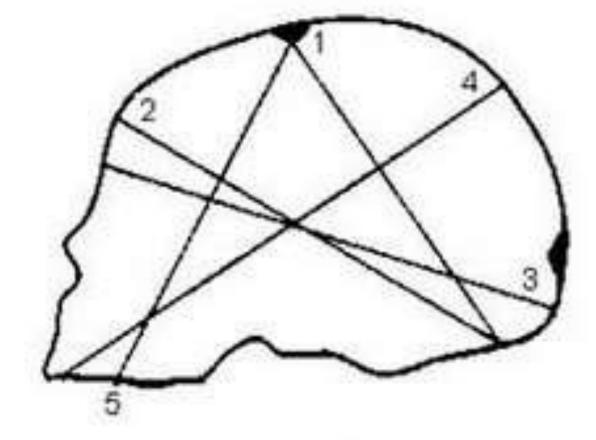

- Suboccipitobregmatic 9.5cm flexed vertex presentation
- 2 Suboccipitofrontal 10.5cm partially deflexed vertex
- 3 Occipitofrontal 11.5cm deflexed vertex
- 4 Mentovertical 13cm brow
- 5 Submentobreamatic 9.5cm face

#### Pre-requisites for OVD

- According to RCOG green top guidelines number 26, january 2011
- -Devided into 3 sections; <u>full abdominal & vaginal examination</u>, <u>preparation of the</u> mother, and preparation of the staff.

# 1- FULL ABDOMINAL & VAGINAL

- 1- Head is ≤1/5th palpable per abdomen
- 2-Vertex presentation.
- 3- Cervix is fully dilated and the membranes ruptured.
- 4- Exact position of the head can be determined so proper placement of the instrument can be achieved.
- 5- Assessment of caput and moulding.
- 6- Pelvis is deemed adequate. Irreducible molding may indicate CPD.

#### Pre-requisites for OVD

- 1-Clear explanation should be given and informed consent obtained.
- 2-Appropriate analgesia is in place for mid-cavity rotational deliveries. This will usually be a regional block.
- 3-A pudendal block may be appropriate, particularly in the context of urgent delivery.
- 4-Maternal bladder has been emptied recently. Indwelling catheter should be removed or balloon deflated.
- 5-Aseptic technique.

### Pre-requisites for OVD

- 1- Operator must have the knowledge, experience and skill necessary.
- 2- Adequate facilities are available (appropriate equipment, bed, lighting).
- 3-Back-up plan in place in case of failure to deliver.
- 4- When conducting <u>mid-cavity deliveries</u>, theatre staff should be immediately available to allow a caesarean section to be performed without delay (less than 30 minutes).
- 5- A senior obstetrician competent in performing mid-cavity deliveries should be present if a junior trainee is performing the delivery.
- 6-Anticipation of complications that may arise (e.g. shoulder dystocia, postpartum hemorrhage)
- 7-Personnel present that are trained in neonatal resuscitation.

## 1-OUTLET

#### Classification of OVD

- -According to the ACOG classification 2000.
- -Classified into; **outlet**, low, mid, and high OVD operations.

#### 1- Fetal scalp visible without separating the labia

- 2- Fetal skull has reached the pelvic floor
- 3- Sagittal suture is in the antero-posterior diameter or right or left occiput anterior or posterior position (rotation does not exceed  $45^{\circ}$ )
- 4- Fetal head is at or on the perineum

#### Classification of OVD

- -According to the ACOG classification 2000.
- -Classified into; outlet, **low**, mid, and high OVD operations.
  - 1- Leading point of the skull (not caput) is at station +2 cm or more and not on the pelvic floor
  - 2-Two subdivisions:
  - A). rotation of  $45^{\circ}$  or less from the occipito-anterior position.
  - B). rotation of more than  $45^{\circ}$  including the occipitoposterior position.

## 3- MID

#### Classification of OVD

- -According to the ACOG classification 2000.
- -Classified into; outlet, low, **mid**, and high OVD operations.
  - 1-Fetal head is no more than 1/5th palpable per abdomen
  - 2- Leading point of the skull is above station plus 2 cm but not above the ischial spines
  - 3-Two subdivisions:
  - A). rotation of  $45^{\circ}$  or less from the occipito-anterior position
  - B). rotation of more than 45° including the occipitoposterior position

#### Classification of OVD

- -According to the ACOG classification 2000.
- -Classified into; outlet, low, mid, and high OVD operations.

Not included in the classification as operative vaginal delivery is not recommended in this situation where the head is 2/5th or more palpable abdominally and the presenting part is above the level of the ischial spines

#### OBSTETRIC FORCEPS

- •This is an instrument designed to aid in the delivery of the fetus by applying traction on the head.
- The credit for the invention of the precursor of the modern forceps to be used on live infants goes to Abū al-Qāsim Khalaf ibn al-'Abbās al-Zahrāwī al-Ansari (936-1013 AC). In most of the European literature they attributed the credit to Peter Chamberlen of England (circa 1600).
- Modifications have led to more than 700 different types and shapes of forceps.



Albucasis (Al-Zahwari) blistering a patient in the hospital at Cordova, 1100 AD.

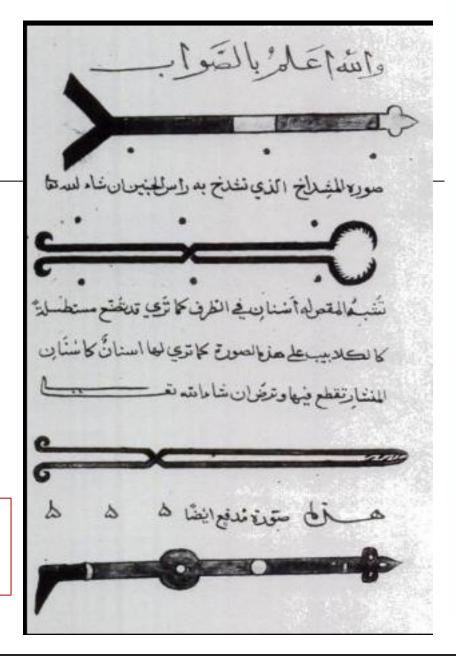



Page from a 1531 Latin translation by Peter Argellata of Al-Zahrawi's treatise on surgical and medical instruments.

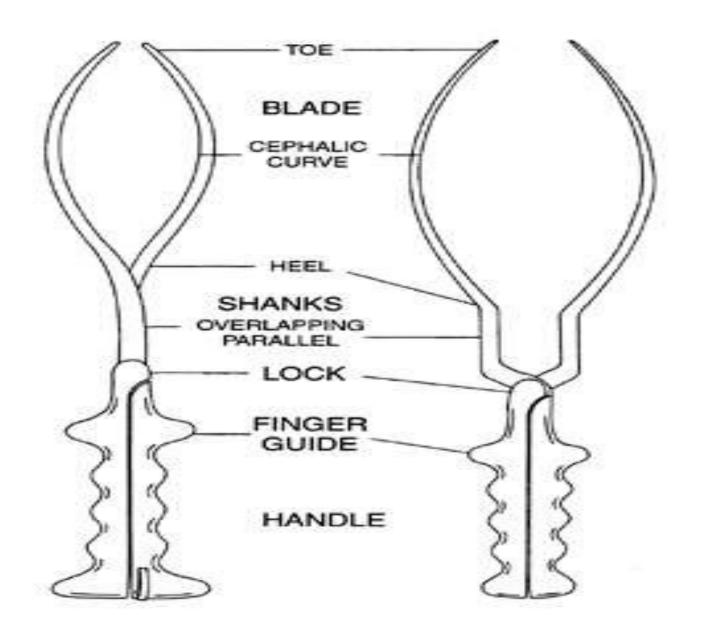

### Basic design of obstetric forceps

#### Note that;

The blades are oval or elliptical and can be fenestrated or solid.

#### Commonly used forceps

#### 1- Simpson forceps

- The most commonly used types of forceps in outlet delivery.
- Has elongated cephalic curve.
- These are used when there is Substantial molding of the fetal head.

#### 2. Elliot forceps

- -Has adjustable pin for regulating the lateral pressure on the handles.
- They are used most often when there is minimal molding.
- More suitable for outlet delivery.

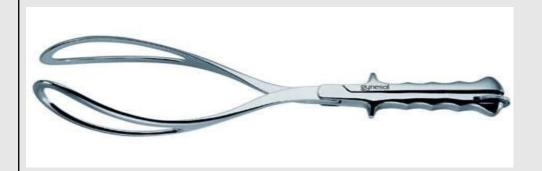

OSAMA WARDA 1:

#### Commonly used forceps

#### 3-Kielland forceps

- Has small pelvic curve and a sliding lock.
- Suitable for head with little molding.
- The most common forceps used for<u>rotational</u> delivery (OP).
- Helps correct asynclitism.

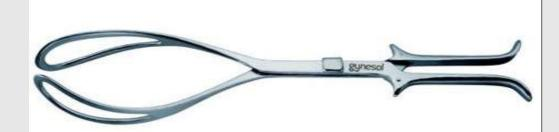

#### 4- Piper's forceps

- Distinct perineal curve.
- Allows for application to the after-coming head in breech delivery.

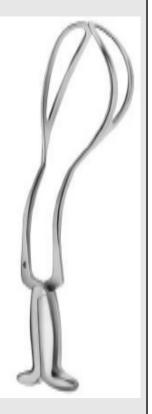

#### Commonly used forceps

#### 5- Tucker-McLane Forceps

- Suitable for fetal head with little molding.
- Used in rotational delivery.

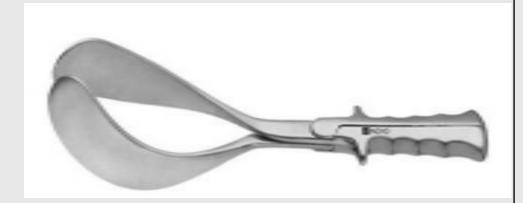

### 6-Braton Forceps & Traction Handle

- Rotational delivery.
- Most importantly used for delivery of OT positions in a platypelloid pelvis.



#### FORCEPS OPERATIVE DELIVERY

- 1- FORCEPS APPLICATION
- 2-GENTLE FORCEPS TRACTION
- 3- DELIVERY OF THE HEAD

#### 1-APPLICATION OF FORCEPS

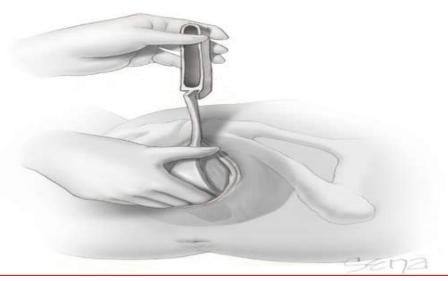

1-The left handle of the forceps is held in the left hand. The blade is introduced into the left side of the pelvis between the fetal head and fingers of the operator's right hand.

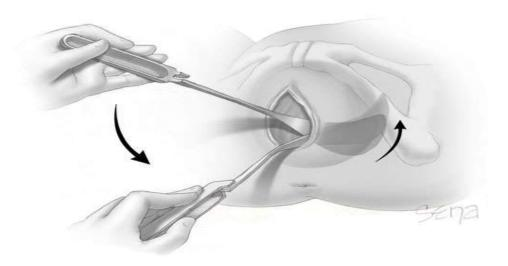

2- Continued insertion of the left blade. Note the arc of the handles as they rotate to be applied to the mother's left.

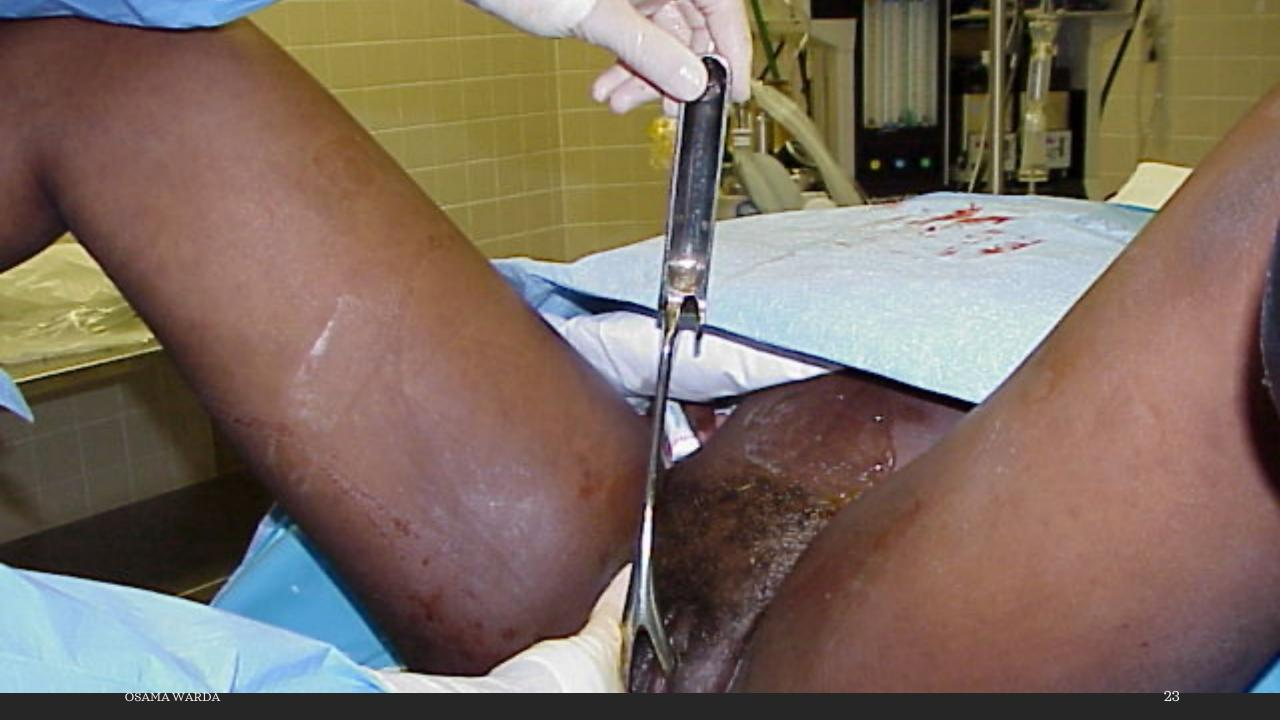

#### 1-APPLICATION OF FORCEPS

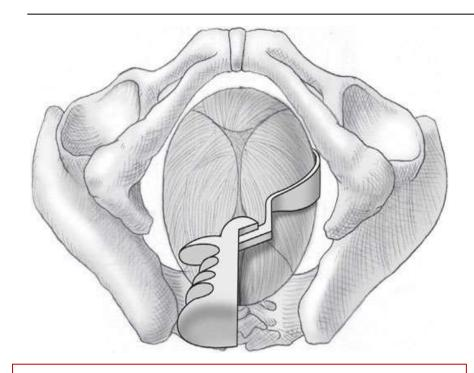

3- First blade (LEFT) in situ.

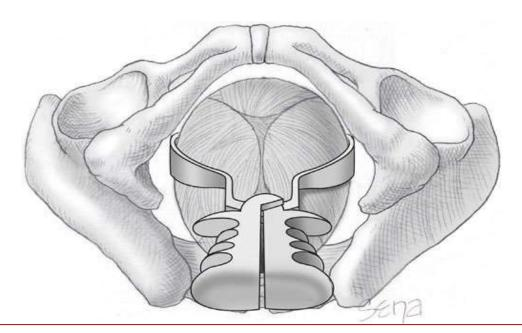

4-Blades symmetrically placed and articulated along occipitomental diameter.

#### 2-FORCEPS GENTLE TRACTION

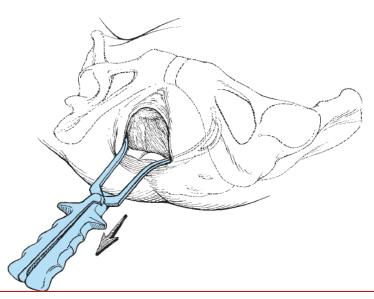

1-With intermittent traction, as the vulva is distended by the occiput, an episiotomy may be performed if indicated.

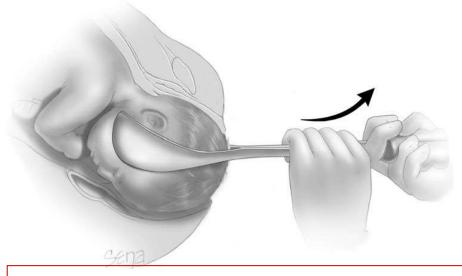

2-Additional horizontal traction is applied, and the handles are gradually elevated, as the handles are raised, the head is extended.

#### 3-DELIVERY OF THE HEAD

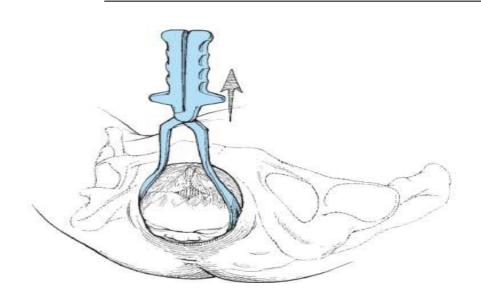

3-Upward traction is continued as the head is delivered.

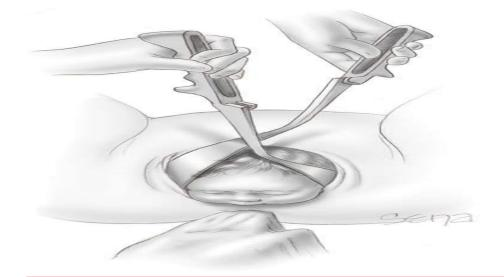

4- Forceps may be disarticulated as the head is delivered. Modified Ritgen maneuver may be used to complete delivery of the head.

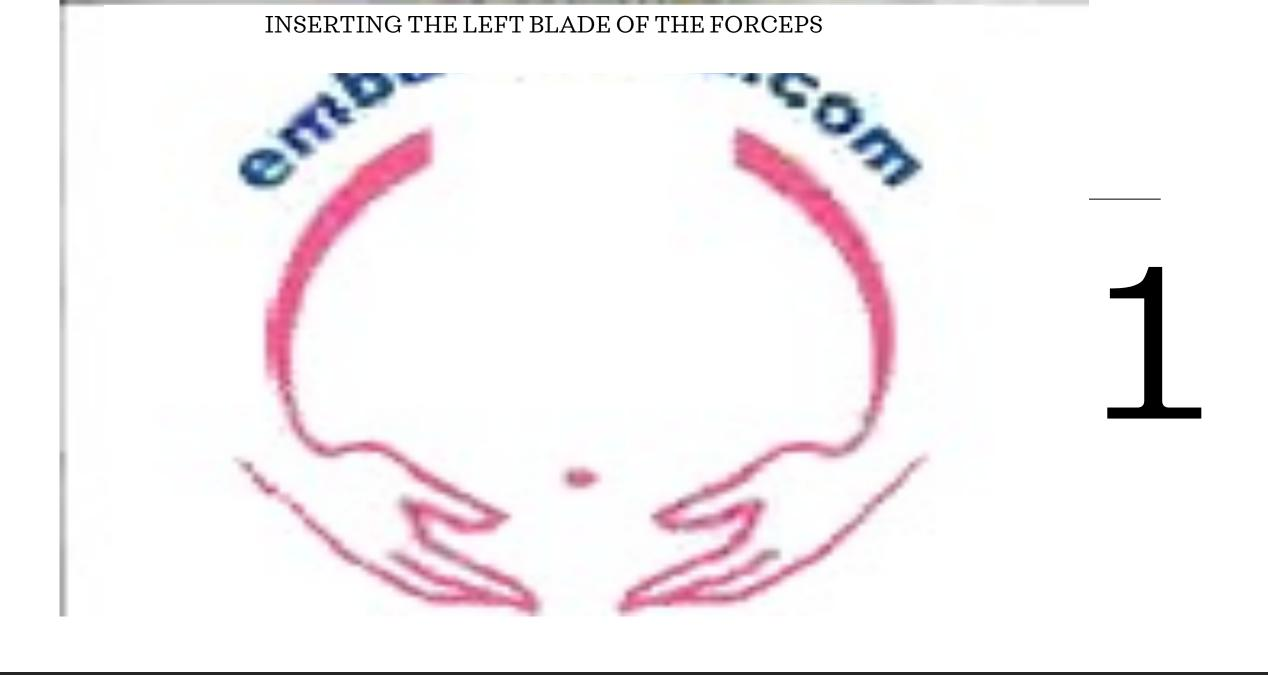

#### VACUUM ASSISTED VAGINAL DELIVERY (VAVD)-THE APPARATUS

#### Synthetic Cups (soft or rigid)

- Hand held disposable rigid Mityvac (down below), Kiwi Omnicup or conventional soft cup ventouse (silastic).
- Higher failure rate than metal cups.
- Less neonatal scalp injuries than metal cups.
- Suitable for straightforward deliveries (no significant caput).

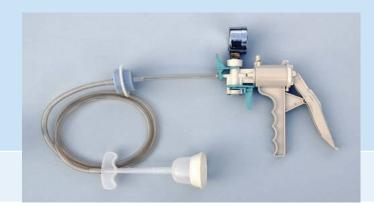

#### **Metal Cups**

- Preferred for delivery of;
  - Occipito-posterior
  - Occipito-transverse.
- Difficult occipito-anterior positions.



#### VACUUM ASSISTED VAGINAL DELIVERY (VAVD)-THE TECHNIQUE

- 1. Position woman in dorsal lithotomy.
- 2. Insert cup, check no maternal tissue is trapped beneath the cup.
- 3. The center of the cup should be over the sagittal suture and about 3 cm in front of the posterior fontanel toward the face.
- 4. Increase scalp suction pressure to around 440 mm Hg (=60 kPa)
  - $= (0.612 \text{Kg/cm}^2).$
- 5. In coordination with contractions and maternal expulsive effort, apply gentle traction in line with the pelvic axis.

#### VACUUM ASSISTED VAGINAL DELIVERY (VAVD)-THE TECHNIQUE

- 6- Maintain pressure and moderate traction between contractions.
- 7- Adequate descent should be verified during each pull.
- 8- If the cup dislodges, exclude fetal scalp or maternal injury before reapplying
- 9-Obtain arterial and venous cord blood gases immediately after delivery.
- 10 Assess and repair any maternal trauma.

After determining position of the head,

- (A) insert the cup into the vagina, ensuring that no maternal tissues are trapped by the cup.
- (B) Apply the cup to the flexion point 3 cm in front of the posterior fontanel, centering the sagittal suture.
- (C) Pull during a contraction with a steady motion, keeping the device at right angles to the plane of the cup. In occipitoposterior deliveries, maintain the right angle if the fetal head rotates.
- (D) Remove the cup when the fetal jaw is reachable

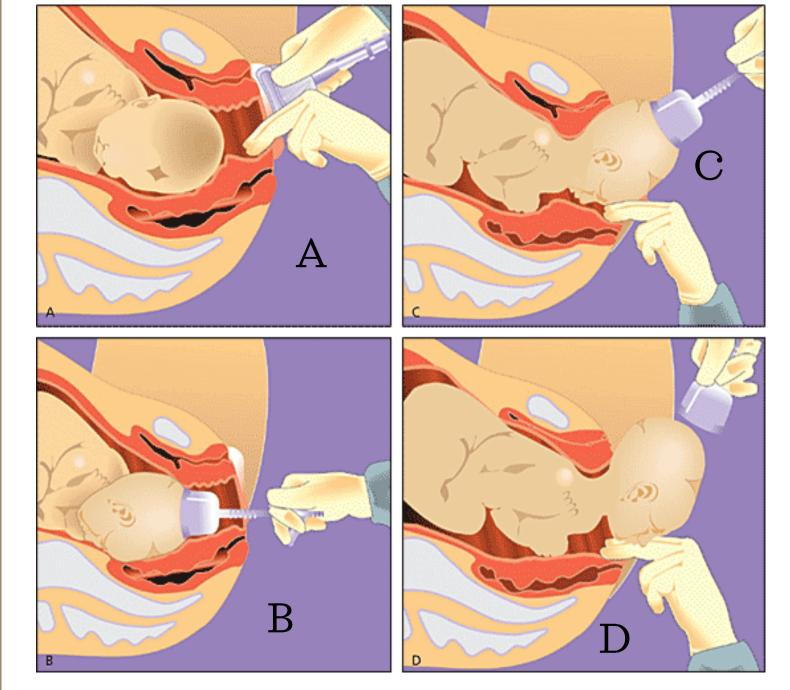

#### VACUUM ASSISTED VAGINAL DELIVERY (VAVD)-THE TECHNIQUE

• <u>Do not</u> apply rocking motion or torque, only steady traction in the line of the birth canal.

#### Stop after:

- 3 "pop-offs" (slipping) of vacuum,
- > 20 minutes elapsed,
- 3 pulls with no progress
- Evidence of fetal scalp injury



#### VACUUM ASSISTED VAGINAL DELIVERY (VAVD)-THE TECHNIQUE

#### Consider abandoning the procedure if:

- 1- The cup dislodges 2 times despite good technical application and delivery is not imminent
- 2- Delivery is not imminent after 15 minutes (evaluate whether to continue with OVD or consider recourse to C-section).
- 3- Sequential use of vacuum and forceps to achieve delivery may result in increased maternal and neonatal morbidity.

#### SERIOUS OMPLICATIONS OF OVD

	COMPLICATION	INSTRUMENT
MATERNAL	1- 3rd and 4th degree perineal tears	> FORCEPS
	2-Extensive or significant vaginal / vulval tear	> FORCEPS
	3- Postpartum hemorrhage	> FORCEPS
FETAL	1- Intra-cranial hemorrhage	> VACUUM
	2- Subaponeurotic (subgaleal hemorrhage)	> VACUUM
	3- Injury of sixth and seventh cranial nerves, Erb palsy	MIXED
	4- Cervical spine injury (fetal)	> FORCEPS (ROTATIONAL)

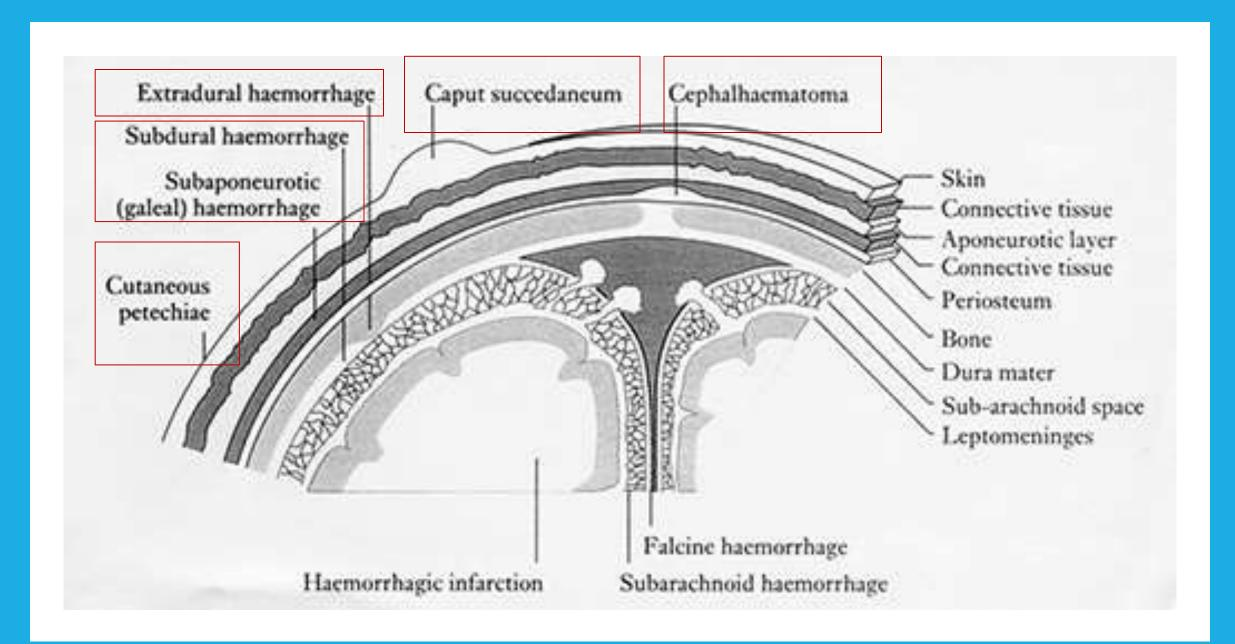

### FREQUENTLY OCCURRING COMPLICATIONS OF OVD

	COMPLICATIONS	INSTRUMENT
3.6.4 (((((((((((((((((((((((((((((((((((		TODOTRO
MATERNAL	1- 1st and 2nd degree perineal tear.	> FORCEPS
	2- Anal sphincter dysfunction & voiding dysfunction.	> FORCEPS (OP POSITION)
	1- Forceps marks on face	FORCEPS
H	2-Cup marking on the scalp (Chignon)	VACUUM
FETAL	3- Cephalhematoma	> VACUUM
Ţ	4- Neonatal jaundice / hyperbilirubinaemia	> VACUUM
	5- Retinal hemorrhage	> VACUUM

#### FORCEPS versus VENTOUSE

	FORCEPS		VENTOUSE
1.	Less likely to result in neonatal morbidity (cephalhaematoma, subgaleal & retinal hemorrhage).	1.	There is an increased incidence of cephal-hematoma, sub-galeal & retinal hemorrhage in the
2.	More likely to result in maternal soft tissue injury.	2.	newborn. Less likely than forceps to result
3.	More likely to result in successful vaginal delivery and will occur over a shorter time.		in successful vaginal delivery. Less use of regional anesthesia. Less serious maternal injury.
4.	Subtle (more delicate) for assisted vaginal deliveries < 36+0 of gestation.	5.	Less pain 24 hours after delivery.

#### PREDICTORS OF COMPLICATIONS

## Higher rates of failure and serious or frequent complications are associated with:

- 1- Higher maternal body mass index (BMI > 30).
- 2- Ultrasound estimated fetal weight > 4,000 g or
- 3-clinically large baby. 4-OP position.
- 5- Mid-cavity delivery or when 1/5 fetal head palpable abdominally.

#### PREVENTIVE MEASURES OF OVD

#### RCOG recommends the following;

- All women should be encouraged to have continuous support during labor as this can reduce the need for operative vaginal delivery.
- 2. Use of upright or lateral positions during 2nd stage of labor.
- 3. Avoiding epidural analgesia.
- 4. Delayed pushing for 1 to 2hrs in primiparous women with an epidural until the urge to push becomes stronger.

#### CONCLUSION

- OVD should be undertaken by a skilled obstetrician with adequate knowledge of pelvic and fetal skull anatomy.
- The same indications and contraindications used for forceps deliveries should be applied to vacuum-assisted deliveries.
- Forceps are associated mostly with maternal morbidity where as vacuums have higher rates of neonatal morbidity.
- Early recognition and abandonment of failing procedure and paramount importance.
- When performed right, children born via OVD have nneurodevelopmental delay when compared to those born via spontaneous vaginal delivery.

- Confirm an Indication for operative vaginal delivery<sup>2</sup>
- Exclude contraindications to operative vaginal delivery<sup>3</sup>
- Be aware of the type of operative vaginal delivery you will be performing<sup>4</sup>
- · Review the risks, benefits, and alternatives to operative vaginal delivery
- Discuss potential complications to the mother and fetus<sup>5</sup>

	<u> </u>			
Ensure	that all prerequisites for operative vagina	I delivery have been fulfi	lled	
Maternal criteria	Fetal criteria	Uteroplacental criteria	Other criteria	
Adequate analgesia	Vertex presentation	Cervix fully dilated	Experienced operator	
<ul> <li>Lithotomy position</li> </ul>	<ul> <li>Fetal head must be engaged in pelvis</li> </ul>	<ul> <li>Membranes ruptured</li> </ul>	who is fully acquainted	
Bladder empty	Position of fetal head must be known	<ul> <li>No placenta previa</li> </ul>	with the use of the	
<ul> <li>Clinical pelvimetry must be</li> </ul>	<ul> <li>Station of fetal head must be ≥ +2</li> </ul>		Instrument	
adequate in dimension and	<ul> <li>Attitude of fetal head and presence of</li> </ul>		The capability to	
size to facilitate an atraumatic	caput succedaneum and/or molding		perform an emergency	
delivery	should be noted		cesarean delivery	
<ul> <li>Verbal or written consent</li> </ul>			If required	
AF0 retation	Vortex procentation no retati	Aft-	l 	
≥45° rotation	Vertex presentation, no rotation		rcoming head in a	
required	or rotation <45° required	vagii	nal breech delivery	
Use rotational forceps	Use "classic" forceps (Simpson, Tucker	-McLane, Use force	ps designed to assist in	
(Kiellands, Barton forceps)	Elliot forceps) OR vacuum extractor (V			
L				
	Tachnical considerations			
	Technical considerations	8		
	Ensure correct placement of the forceps of the forceps of the forceps of the force			
•	Apply traction in concert with maternal ex	xpuisive errorts		
Successful operative Unsuccessful operative				
•		vaginal delivery <sup>9</sup>		
vaginal delivery			-	
Examine the fetus and maternal p		Proceed with cesarean delivery		
for evidence of injury		(no place for combined forceps and vaginal delivery)		

## THANK YOU