

#### **Management of Bronchogenic Carcinoma and Pulmonary Resection**

# Dr. Amr Abdellateef & Sameh I sersar MD FRCSCTS Cardiothoracic Surgery; Faculty of Medicine, Mansoura University, Egypt



## **Objectives:**

# How to manage a case of bronchogenic carcinoma..??

-Diagnosis

-Treatment

-Surgery



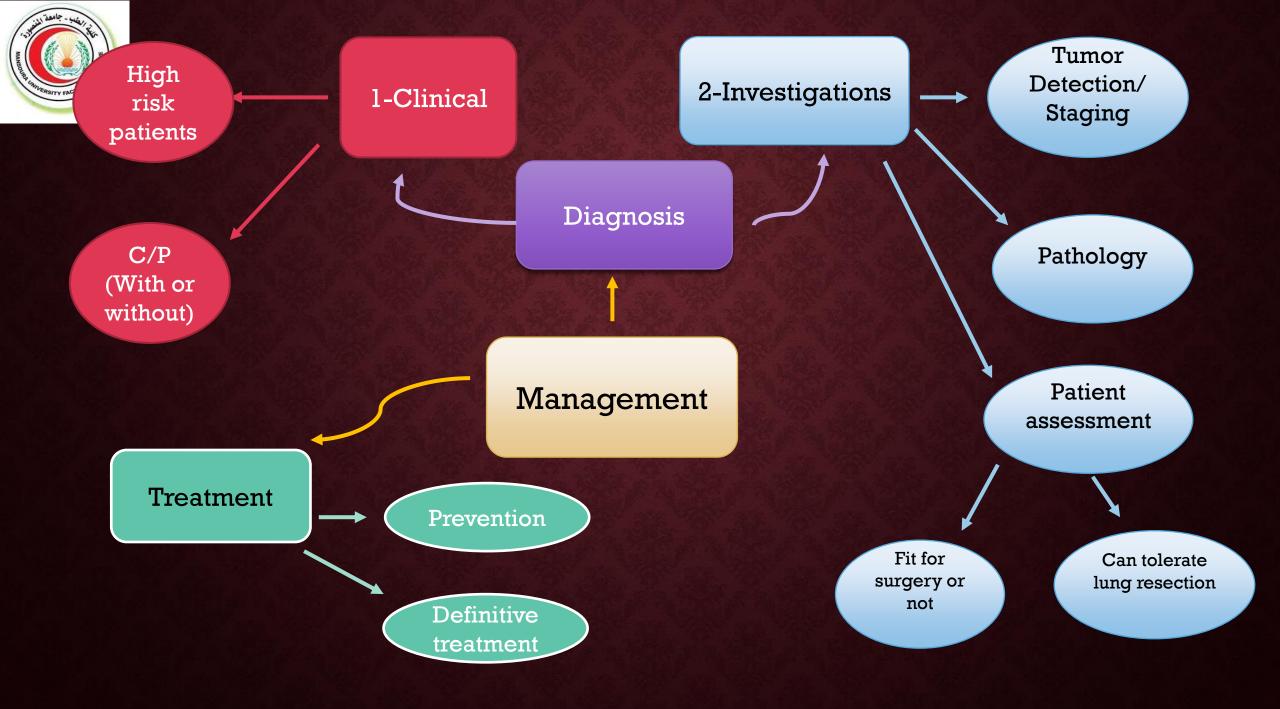



# **HIGH RISK PATIENTS**

-Age: >50 ys

-Gender: M > F

-Hx of Smoking





-Exposure to air pollution -Occupational:--Asbestosis

-Irradiation

-Previous lung pathology(scar carcinoma)
-Genetic (Lung cancer susceptibility genes) :
-epidermal growth factor receptor (EGFR)
-major susceptibility locus influencing lung cancer
risk at 6q23–25p
-marker on chromosome 15



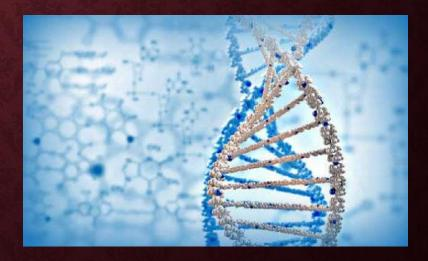



# **CLINICAL PRESENTATION**

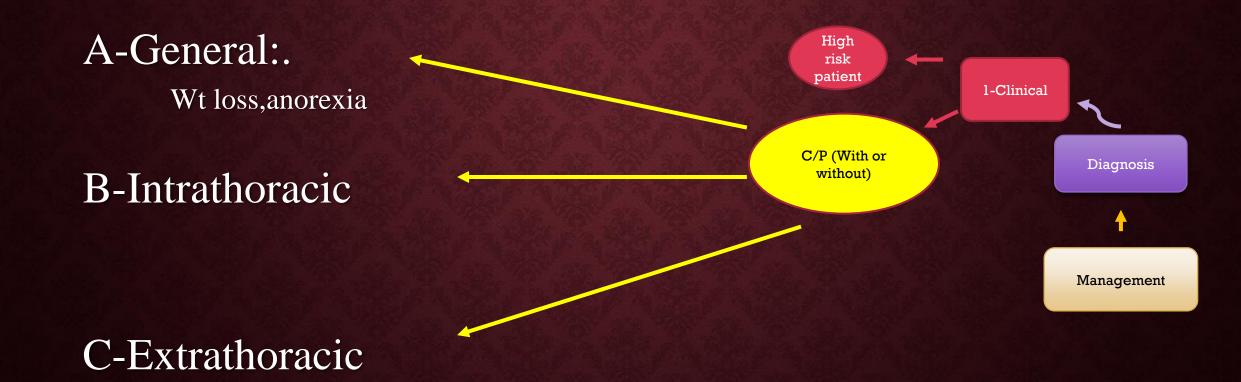



# **B-INTRATHORACIC**

**Pleural Effusion** 

#### 1-Bronchopulmonary

2-pleural effusion

3- Mediastinal syndrome (compressive symptoms)

4-Superior sulcus(Pancoast) syndrome

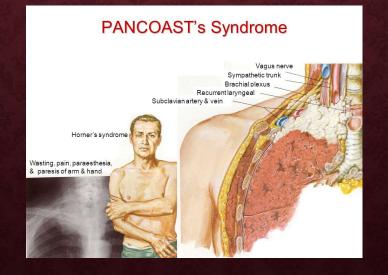

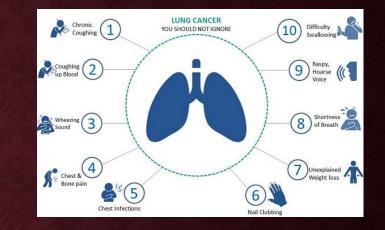

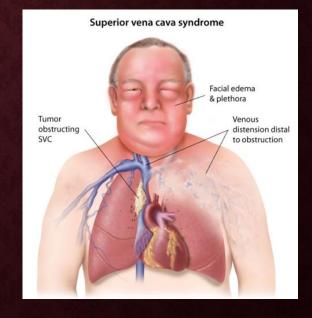



#### Bronchopulmonary manifestations:-

#### A) Peripheral or small:-

1-Asymptomatic (more common)

2-symptomatic (less common)

B) Central or large:-

1-Symptomatic (more common)

### Location of lung cancer

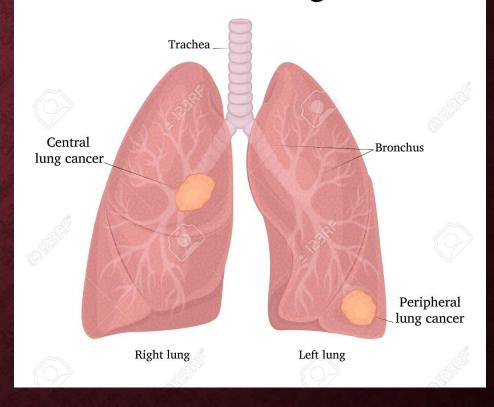

2-Asymptomatic (less common)



Symptomatic

-non obstructive:

chronic cough, hemoptysis, vague chest pain

and secondary pneumonitis.

-obstructive :

.. Partial: recurrent bouts of pneumonia, bronchitis, bronchiectasis

and lung abscess.

..Complete: atelectasis and necrosis of distal lung.

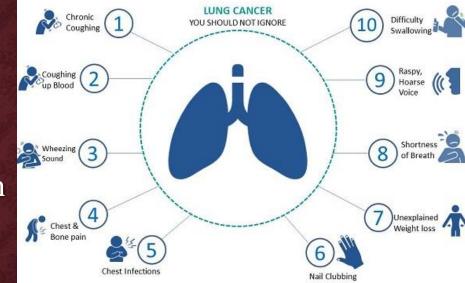



# **C-EXTRATHORACIC**

#### 1-Distant metastasis:

#### bone, liver and brain

# 2-Paraneoplastic syndrome (small cell lung cancer)

Endocrinological Hypercalcemia (PTH-RP) Hyponatremia (SIADH) Cushing's syndrome (ACTH) Gynecomastia (beta hCG) Galactorrhea (prolactin) Hypoglycemia Acromegaly

Nonbacterial thrombotic endocarditis Vasculitis Neurologic Peripheral neuropathy Cerebellar degeneration Encephalomyelitis Lambert-Eaton syndrome Musculoskeletal/dermatological Clubbing Hypertrophic pulmonary osteoarthropathy Dermatomyositis Polymyositis Hematological/vascular Anemia Autoimmune hemolytic anemia Leukocytosis Eosinophilia Monocytosis Thrombocytosis Ildiopathic thrombocytopenic purpura Trousseau's syndrome

Miscellaneous Fever Renin hypertension Membranous nephropathy Hyperuricemia/hypouricemia

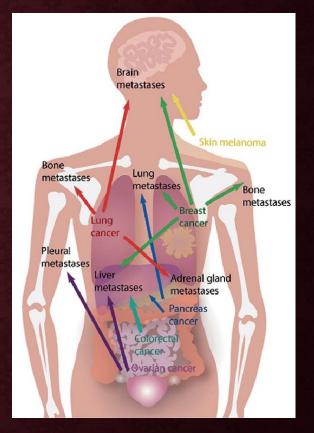

PTH-RP: Parathyroid hormone related peptide, SIADH: Syndrome of inappropriate antidiuretic hormone hypersecretion, ACTH: Adenocorticotropic hormone, hCG: Human chorionic gonadotropin



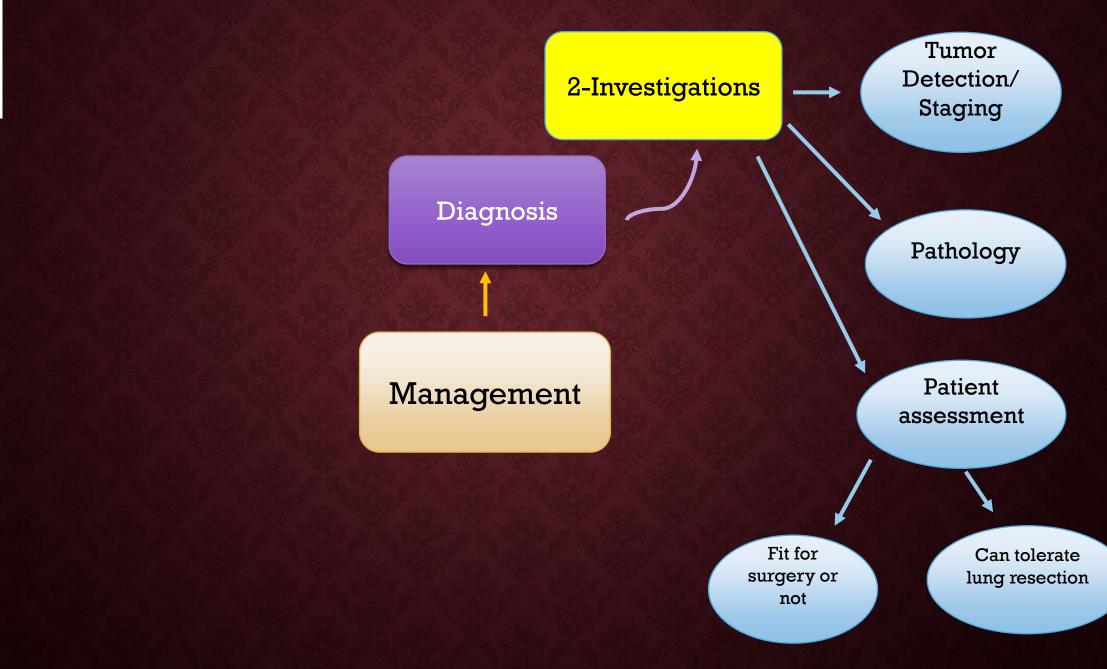



### TNM classification (8<sup>th</sup> edition):

#### ging of Lung Ca.

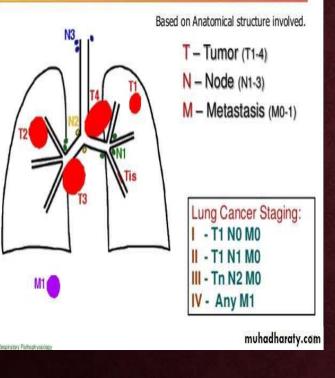

	TNM 8 <sup>th</sup> - Primary tumor characteristics
T <sub>x</sub>	Tumor in sputum/bronchial washings but not be assessed in imaging or bronchoscopy
To	No evidence of tumor
T <sub>is</sub>	Carcinoma in situ
T <sub>1</sub>	$\leq$ 3 cm surrounded by lung/visceral pleura, not involving main bronchus
T <sub>1a(mi)</sub>	Minimally invasive carcinoma
T <sub>1a</sub>	≤1 cm
T <sub>1b</sub>	> 1 to ≤ 2 cm
T <sub>1c</sub>	> 2 to ≤ 3 cm
T <sub>2</sub>	> 3 to ≤ 5 cm or involvement of main bronchus without carina, regardless of distance from carina or invasion visceral pleural or atelectasis or post obstructive pneumonitis extending to hilum >3 to ≤4cm
T <sub>2b</sub>	>4 to ≤5cm
T <sub>3</sub>	>5 to <7cm in greatest dimension or tumor of any size that involves chest wall, pericardium, phrenic nerve or satellite nodules in the same lobe
T <sub>4</sub>	>7cm in greatest dimension or any tumor with invasion of mediastinum, diaphragm, heart, great vessels, recurrent laryngeal nerve, carina, trachea, oesophagus, spine or separate tumor in different lobe of ipsilateral lung
$N_1$	Ipsilateral peribronchial and/or hilar nodes and intrapulmonary nodes
2	Ipsilateral mediastinal and/or subcarinal nodes
3	Contralateral mediastinal or hilar; ipsilateral/contralateral scalene/ supraclavicular
M1	Distant metastasis
$M_{1a}$	Tumor in contralateral lung or pleural/pericardial nodule/malignant effusion
M <sub>1b</sub>	Single extrathoracic metastasis, including single non-regional lymphnode
M <sub>1c</sub>	Multiple extrathoracic metastases in one or more organs

T/M	Label	NO	N1	N2	N3
T1	Tla≤l	IA1	IIB	IIIA	IIIB
	T1b >1-2	IA2	IIB	IIIA	IIIB
	T1c >2-3	IA3	IIB	IIIA	IIIB
T2	T2a Cent, Yisc Pl	IB	IIB	IIIA	IIIB
	T2a >3-4	IB	IIB	IIIA	IIIB
	T2b >4-5	IIA	IIB	IIIA	IIIB
T3	T3 >5.7	IIB	IIIA	IIIB	IIIC
	T3 Inv	IIB	IIIA	IIIB	IIIC
	T3 Satell	IIB	IIIA	IIIB	IIIC
T4	T4 >7	IIIA	IIIA	IIIB	IIIC
	T4 Inv	IIIA	IIIA	IIIB	IIIC
	T4 Ipsi Nod	IIIA	IIIA	IIIB	IIIC
M1	Mla Contr Nod	IVA	IVA	IVA	IVA
	M1a PI Dissem	IVA	IVA	IVA	IVA
	M1b Single	IVA	IVA	IVA	IVA
	M1c Multi	IVB	IVB	IVB	IVB



#### \*\*WHO HISTOLOGIC CLASSIFICATION OF BRONCHOGENIC CARCINOMA:-

#### 1-Non small cell lung cancer(NSCLC)

2-Small cell lung cancer (SCLC)



#### **1-Tumour detection and staging**

#### 1-Radiological

2-Tumour markers

3- Metastatic workup

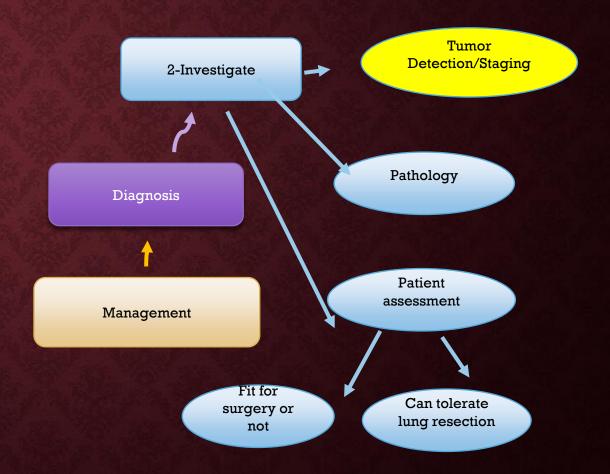



**Radiological** 



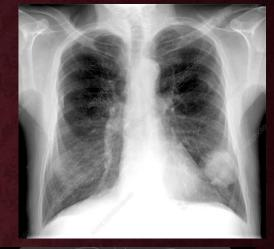

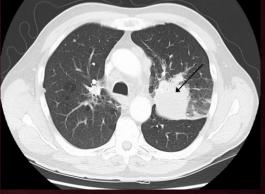

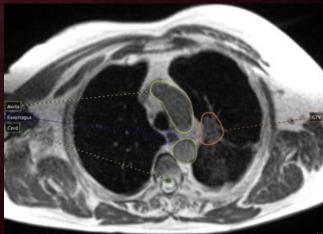

**-** CT

- CXR

-MRI (infiltration to the surroundings)



#### **Metastatic workup**

-PET scan(whole body) 18-fluorodeoxyglucose (18FDG PET scan)

....standard uptake value (SUVmax) ..2.5

#### -Abd.US,CT :liver,adrenal

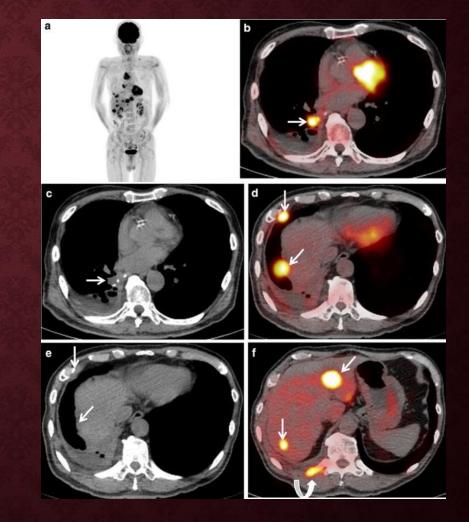

-CT brain



#### **2-Detection of pathology**

1-Sputum cytology 2-Tissue and LN biopsy:a-needle biopsy---FNAB(trans;thoracic, bronchial, osophagial) ---true cut b-Endoscopic: -bronchoscopy:-punch -EBUS -brushing -lavage - Mediastinoscopy - VATS c-open biopsy 3-Pleural or pericardial aspiration

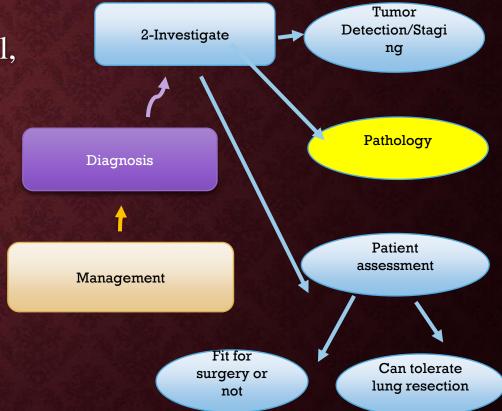



#### -True cut needle biopsy

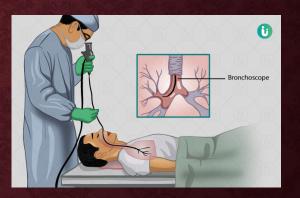

#### -Bronchoscopy

#### -Mediastinoscopy

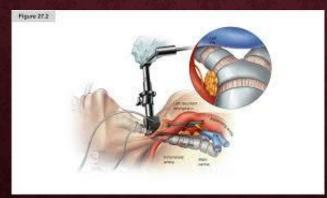

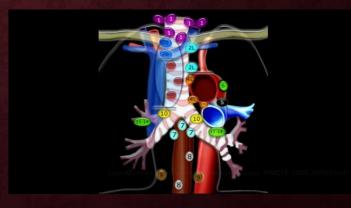



#### VATS biopsy

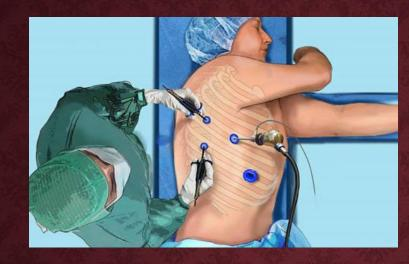

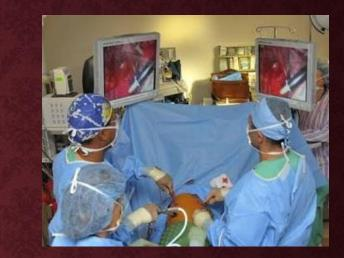

#### Open biopsy

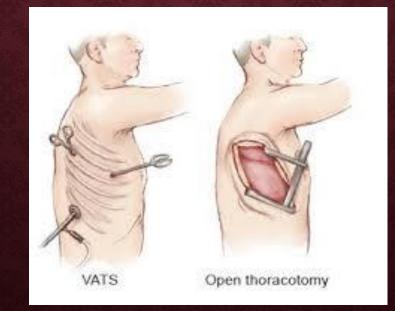



#### Pleural aspiration(pleurocentesis)

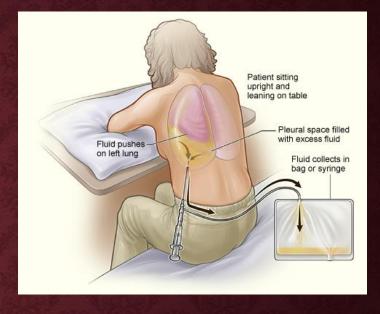

#### Pericardial aspiration(pericardiocentesis)

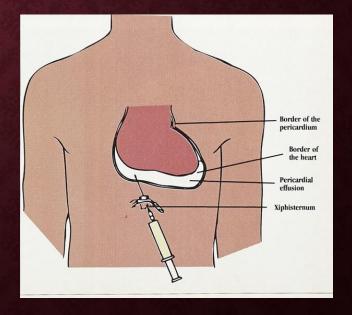



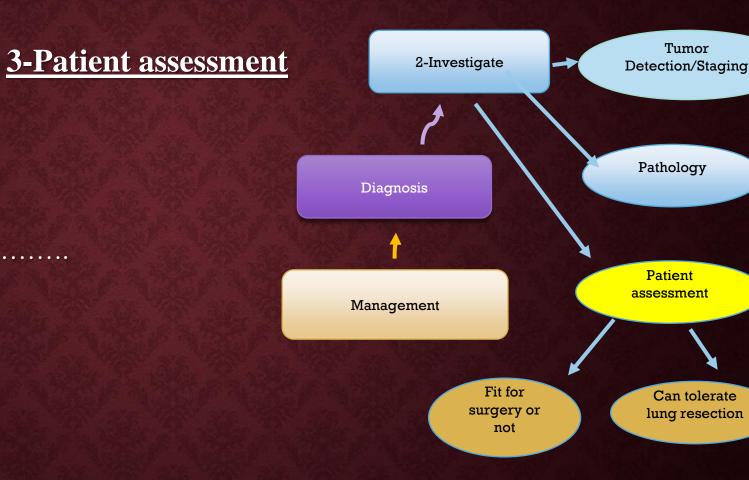

1-Routine preoperative evaluation:-Lab: CBC, LFT, RFT, .....-ECG-Echo

2-Pulmonary function tests



# **Treatment**

#### 1-Prevention:-

1- Prevention of predisposing factors Management 2-screening **2-Definitive treatment:** Treatment Prevention 1-Bronchoscopic 2-Surgical Definitive treatment 3-Adjuvent therapy:--Chemotherapy - Radiotherapy - Immunotherapy

Treatment is tailored according to the individual pathology and staging



#### **<u>1-Prevention:-</u>**

1- Prevention of predisposing factors

-Smoking

-Exposure to pollution

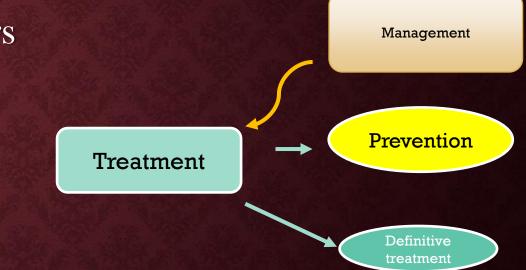

2-Screening

-Early diagnosis (By CT chest) and treatment...



#### **2-Definitive treatment:**

1-Bronchoscopic
2-Surgical
3-Adjuvent therapy:-Chemotherapy
- Radiotherapy

- Immunotherapy

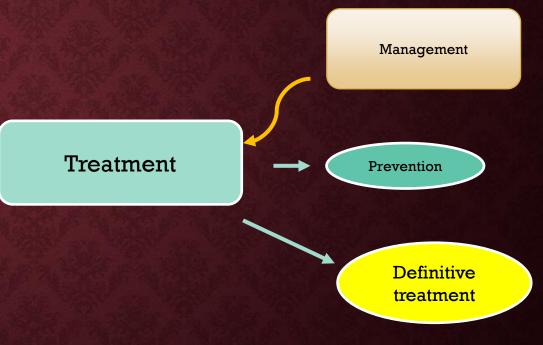





#### used in:

1-advanced disease to relieve bronchial obstruction (Palliative ttt)

2-unfit patient for surgery (Palliative ttt)

3-local endobronchial recurrence

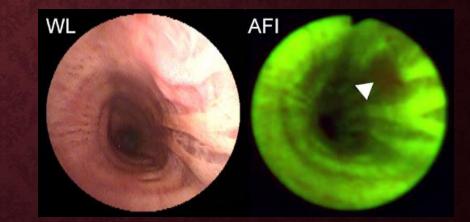

4- local endobronchial occult carcinoma (autofluorescence bronchoscopy)



#### In the form of:-

- -Photodynamic therapy
- -Thermal Laser Ablation(Nd YAG,CO2)
- -Brachytherapy
- -Cryotherapy
- -Electrocautery
- -Argon Plasma Coagulation-Stents

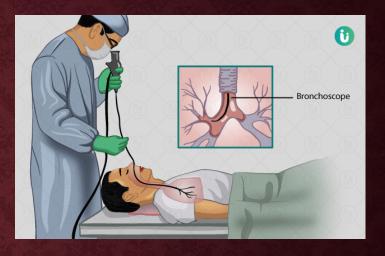

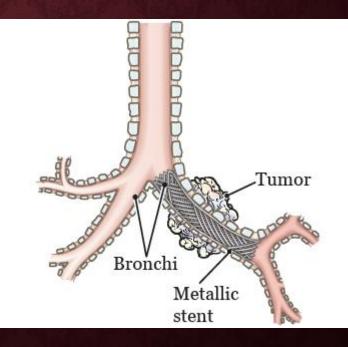







#### -Open thoracotomy

-VATS (Thoracoscopic surgery)

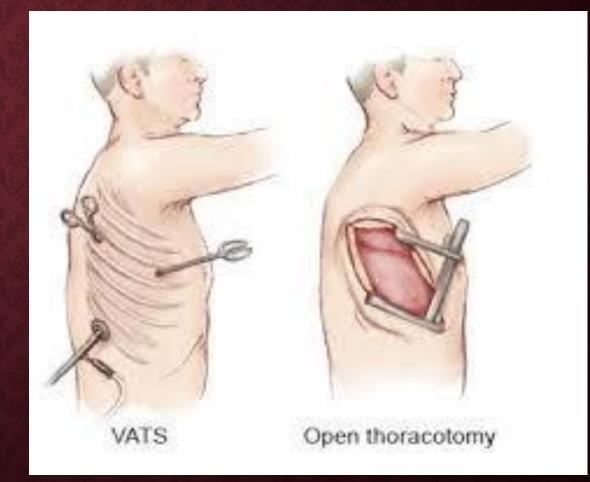



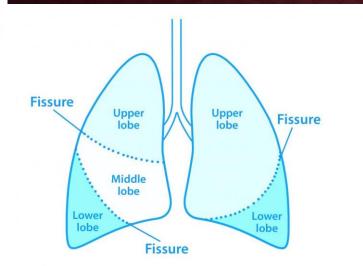

#### Wedge Resection of the Lung

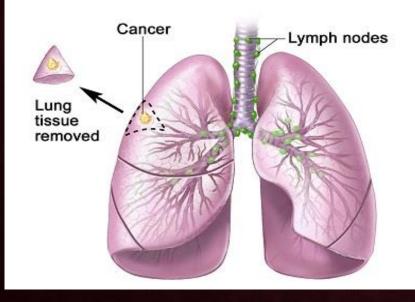

# Types of pulmonary resections.....

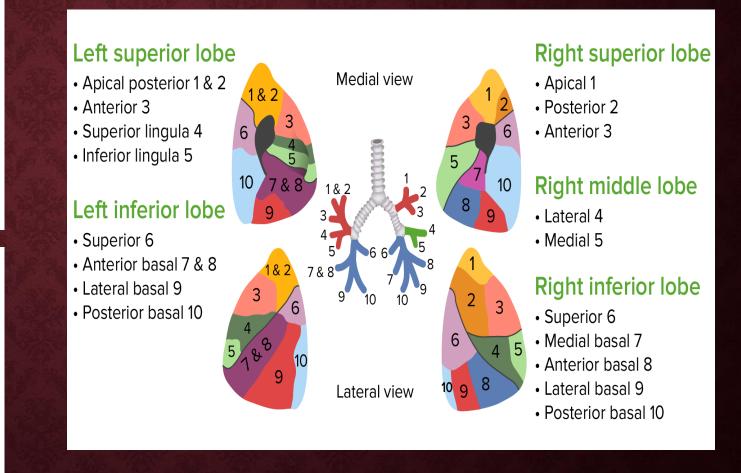



# SURGERY

#### Lobectomy

(either open or thorascopic)

Segmentectomy Wedge Resection

1 lobe removed Diagram showing the semoval of one lobe of the lung (lobestismy) Copyright & Cancertele UK

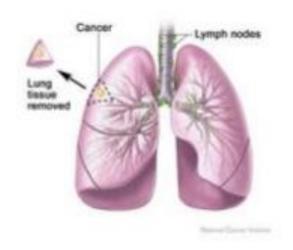

Bronchoplasty Sleeve lobectomy Bi-lobectomy Pneumonectomy Bronchoangioplasic

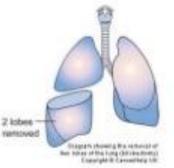

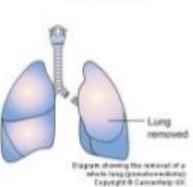



# Surgeries

- Pneumonectomy
- 2. Lobectomy
- 3. Wedge resection
- 4. Segmental resection
- 5. Sleeve lobectomy

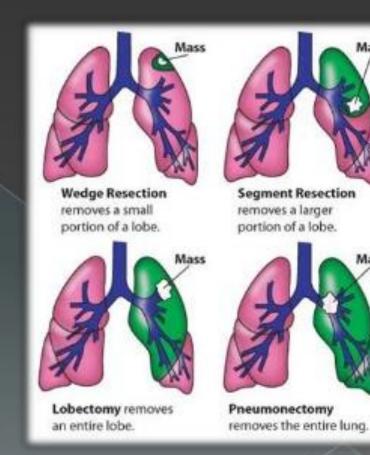



# Collective treatment is tailored according to ...

# -Pathology

-Staging

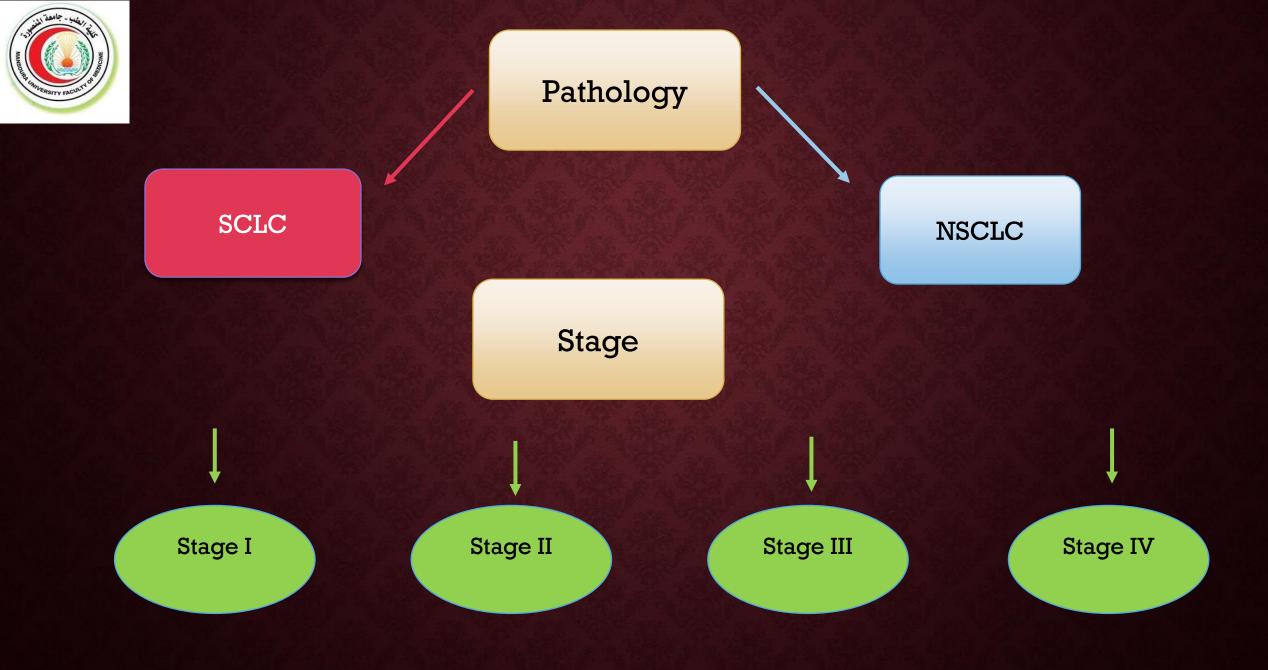

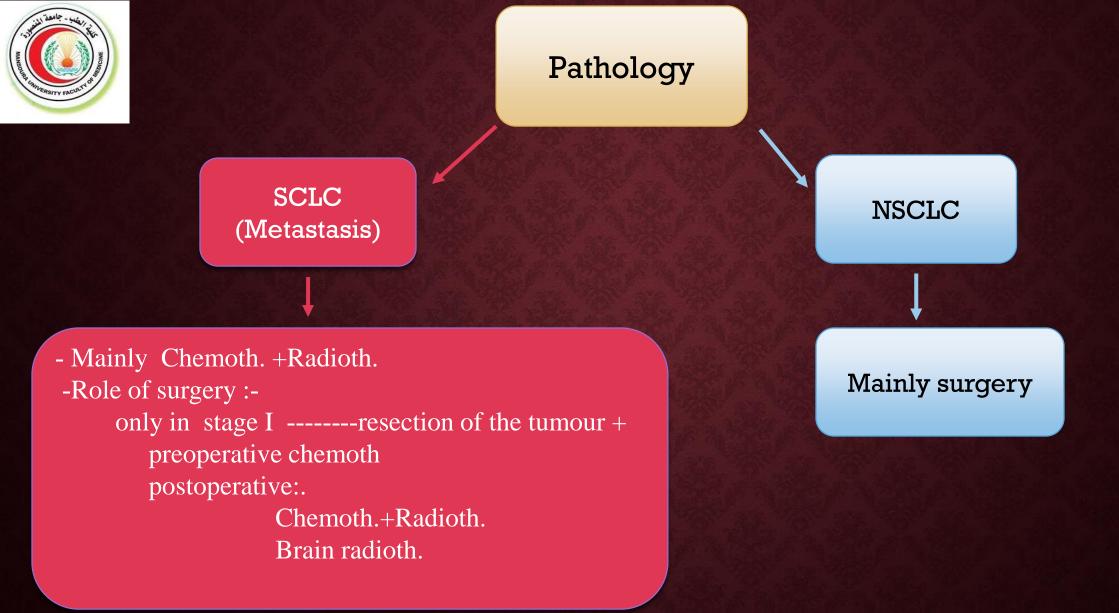

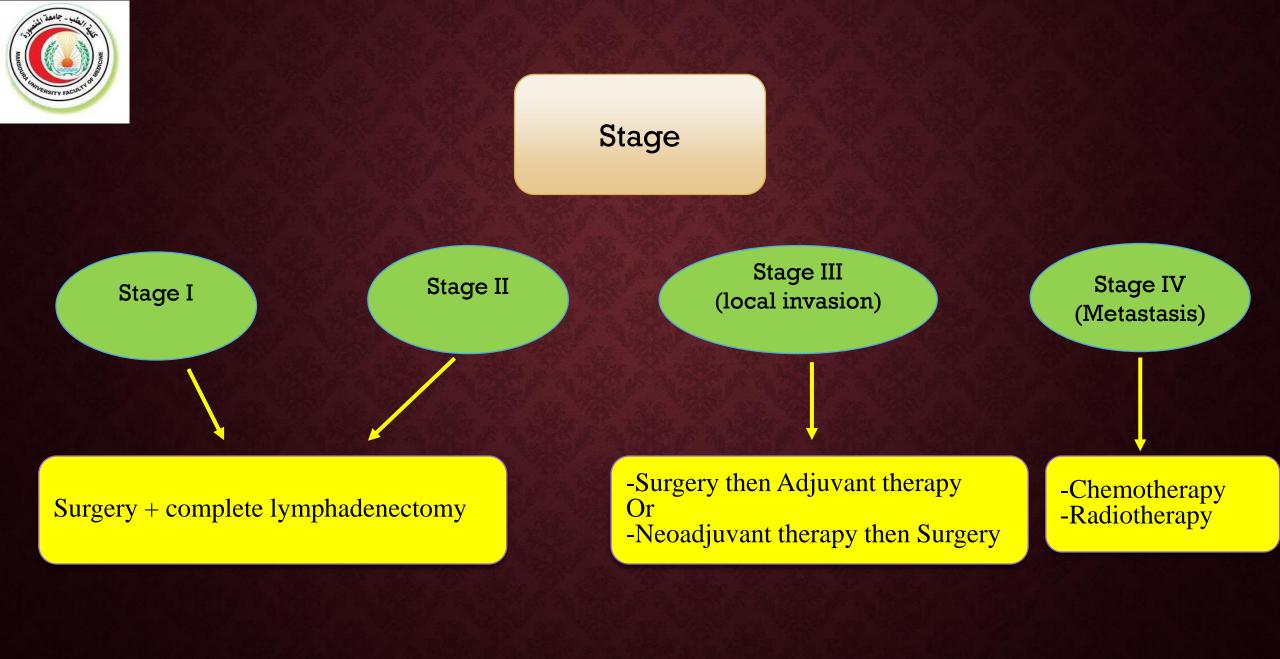



### Invasive lung cancer

### SVC invasion

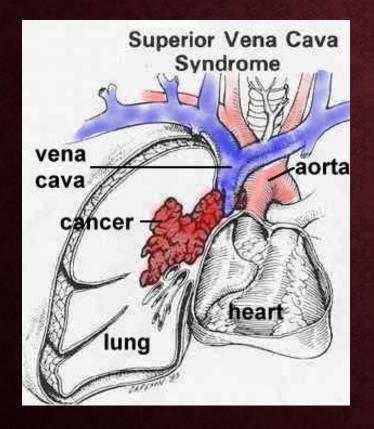

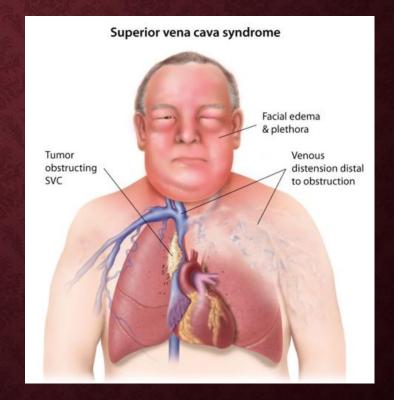



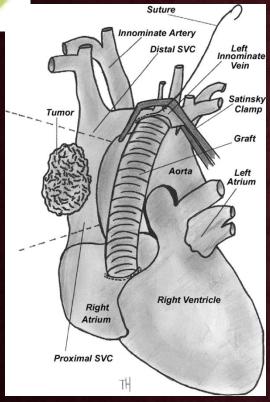

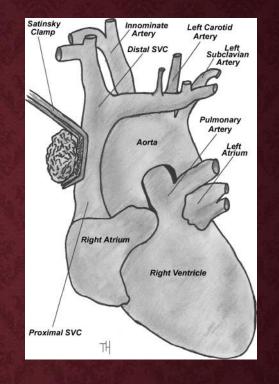

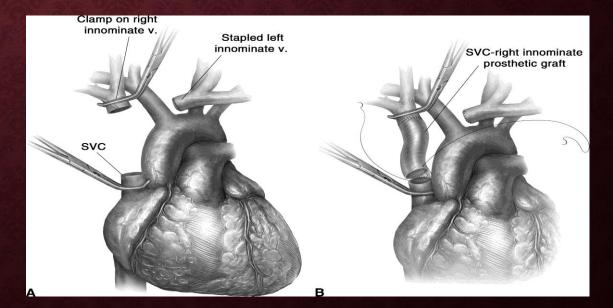



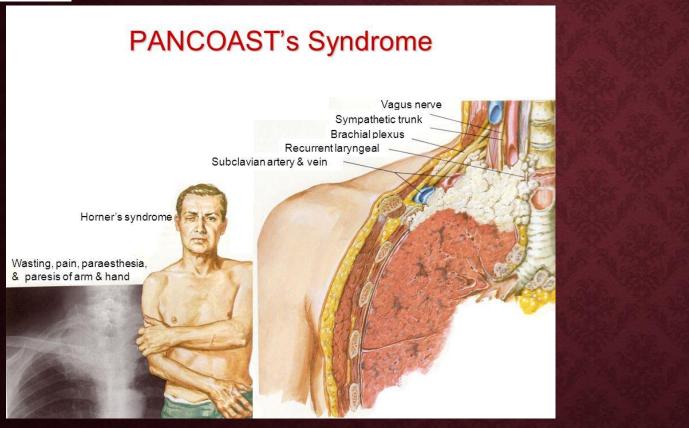

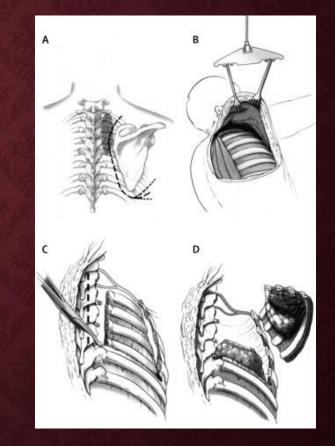



### Chest wall invasion

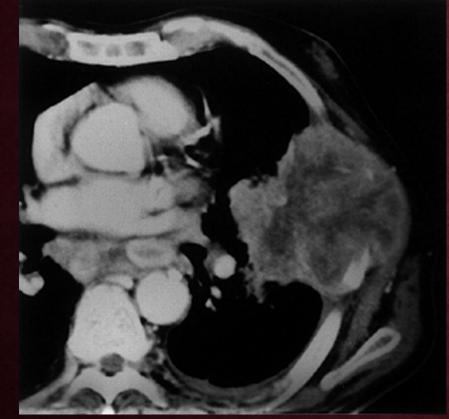

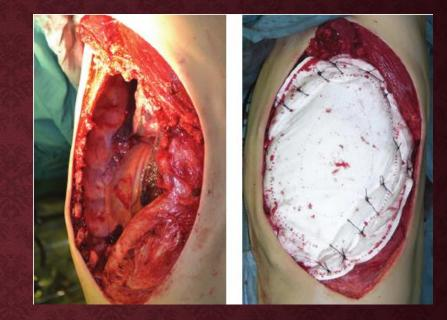

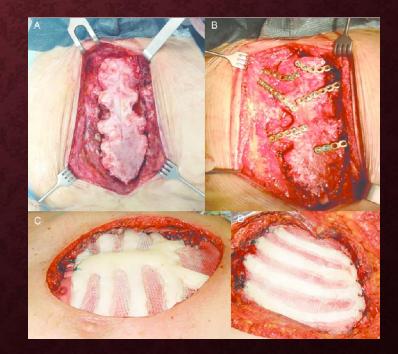



# Conclusion....





#### References:

#### Shields' GENERAL THORACIC SURGERY

VOLUME ONE

JOSEPH LOCICERO, III RICHARD H. FEINS YOLONDA L. COLSON GAETANO ROCCO

🐐 Wolters Kluwer

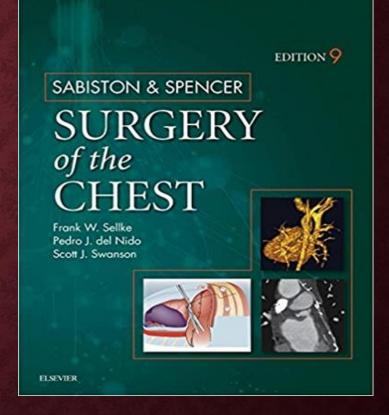



# Thank you