

 A 35-year-old obese lady noted loss of vision in both eyes lasting seconds after pending over to pick up a box. She developed a headache 2 weeks earlier.

On examination, visual acuity was 6/6 in both eyes.
Her visual fields were constricted in both eyes.

 Fundus examination revealed; bilateral optic disc edema with dilated and tortous retinal veins

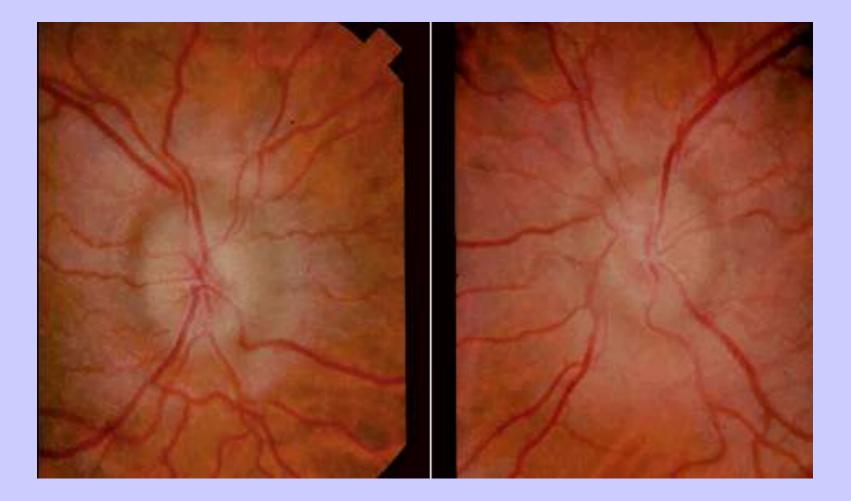

Diagnostic Features

- A. Symptoms
- B. Vision
- C. Bilaterality
- D. Field.

Differential Diagnosis

Investigations

